

WARD TRAUMA CARE **Thoracic bracing Case discussion**

Facilitator resource kit



Clinical Skills Development Service



Queensland Trauma Education

The resources developed for Queensland Trauma Education are designed for use in any Queensland Health facility that cares for patients who have been injured as a result of trauma. Each resource can be modified by the facilitator and scaled to the learners needs as well as the environment in which the education is being delivered, from tertiary to rural and remote facilities.

Developed by

Dr Frances Williamson- Staff Specialist Emergency Physician - Metro North Health

Thanks to Chris Smith, Senior Physiotherapist, Royal Brisbane and Women's Hospital for brace resource

Reviewed by

Tracey McLean, Simulation Educator, CSDS

Zac Woodbridge, Simulation Educator - Physiotherapist, CSDS

Education Working Group, Statewide Trauma Clinical Network – Clinical Excellence Queensland

Queensland Trauma Education

Ward trauma care – Thoracic bracing: Case discussion – Facilitator resource kit Version 1.0

Published by the State of Queensland (Clinical Skills Development Service), 2022



This document is licensed under a Creative Commons Attribution 3.0 Australia licence. To view a copy of this licence, visit <u>https://creativecommons.org/licenses/by/3.0/au</u>.

© State of Queensland (Metro North Hospital and Health Service through the Clinical Skills Development Service) 2022

You are free to copy, communicate, and adapt the work, as long as you attribute the Metro North Hospital and Health Service through the Clinical Skills Development Service. For more information, please contact Clinical Skills Development Service, Royal Brisbane and Women's Hospital, Herston, Queensland +61 3646 6500, <u>CSDS-Admin@csds.gld.edu.au</u>.

An electronic version of this document is available via csds.qld.edu.au/qte

Disclaimer: The content presented in this publication is distributed by the Queensland Government as an information source only. The State of Queensland makes no statements, representations or warranties about the accuracy, completeness or reliability of any information contained in this publication. The State of Queensland disclaims all responsibility and all liability (including without limitation for liability in negligence) for all expenses, losses, damages and costs you might incur as a result of the information being inaccurate or incomplete in any way, and for any reason reliance was placed on such information.

About this training resource kit

This resource kit provides the learner with knowledge for the choice and use of thoracic bracing with spinal column injury.

National Safety and Quality Health Service (NSQHS) Standards



Target audience

Ward medical, nursing, and physiotherapy clinicians

Duration

30 minutes

Group size

Suited to small group participation

Learning objectives

By the end of this session the participant will be able to:

- Identify imaging studies used in the diagnosis of thoracic injury
- Describe the importance of clinical examination on management decisions
- Discuss the options for thoracic brace types

Facilitation guide

- 1. Facilitator to use case discussion to explore thoracic spinal injury imaging and management.
- 2. Thoracic braces (if available) can be used to demonstrate the features and application on participants.

Overview of thoracic bracing for ward patients

One option for management of thoracic trauma is conservative, or non-operative, care. This may involve the use of bracing and support devices. The initial assessment involves clinical examination for high-risk features and utilisation of imaging studies to determine the most appropriate bracing method.

Further reading

Orthobullets Thoracic Spine		
Publication	Orthobullets	
Link	https://bit.ly/3RiOVZu	

Title of reading Thoracolumbar injury classification and severity score (TLICS)			
Organisation	Radiopaedia		
Link	https://bit.ly/3ASLJMV		

Case discussion

Case study

A 26-year-old female is admitted to the ward with a thoracic spine fracture after falling from her horse. She has no other identified injuries.

Question and answer guide

1. What is meant by 'spinal injury'?

Spinal injury can be defined as bony trauma or injury that involves the spinal cord. The initial clinical examination is important to delineate the likelihood of spinal cord injury in addition to bony fractures.

2. What imaging studies are used to identify spinal injuries?

For each patient, the most appropriate imaging studies will be chosen depending on the mechanism of injury, the clinical examination findings, the urgency of the investigations and availability. Each imaging study has different uses, indications and will deliver varied information.

- **Plain film / X-ray** is often used in low velocity trauma, including falls from standing. It may miss injury unless significant as subtle fractures are often hard to identify.
- **CT (Computed Tomography)** is the modality of choice for high velocity trauma and will delineate the injury profile including associated injuries. CT can provide basic information on disc pathology and arterial contrast is used in setting of potential vascular injury.
- **MRI (Magnetic Resonance Imaging)** is used to define ligamentous, disc and spinal cord injury. Whilst the most accurate imaging study, it takes time to acquire and is not used in acute multi-system trauma due to acquisition challenges.

3. What constitutes the 'thoracic' spine?

The thoracic spine is between the cervical and lumbar vertebrae. There are 12 thoracic vertebrae (T1-12).

Each thoracic vertebrae (t-spine) articulates with a rib at a costal facet. Vertebral body size increases from T1-T12.

The thoracic spine allows some rotation but minimal flexion and extension.

4. What mechanism of injury is likely to result in a thoracic spine fracture?

Burst fractures typically occur with axial load and flexion, most often occurring at T10-L2. Road traffic crashes and falls from height contribute around 65% of injuries (1).

5. What concurrent injury are common with thoracic fractures?⁽¹⁾

Thoracic fractures are associated with other fractures of the spine in approximately 20% of cases and a high index of suspicion should prompt further imaging if identified.

Concurrent abdominal and chest trauma is most common with spinal injuries involving the cord and should prompt careful assessment if present. Burst fractures from road traffic crashes with lap belts are associated with abdominal visceral injury.

Additional long bone fractures are important to identify as they may impact on mobility and rehabilitation processes.

A thorough examination is undertaken to identify the investigations required to exclude other injury.

6. How are thoracic fractures managed?

Management decisions are determined by several factors including:

- Associated injuries
- Level of injury
- Neurological deficits
- Stability of fracture segments

Management can operative or non-operative. Often the decision is determined by the clinical examination (level of injury, identification of complete/incomplete injury, associated injury profile and co-morbid factors).

Non operative management is used when the fracture segment is determined to be stable and there are no neurological deficits. Mechanical stability occurs when the posterior ligament complex is intact. In this scenario bracing is used for comfort to allow mobilisation, as prolonged bed rest is associated with complications including pneumonia and DVT (Deep Vein Thrombosis). Neurological deficits are documented using the ASIA grading scale with an assessment of motor, sensory and perianal function.

Operative management involves instrumentation with or without decompression of fracture segments. Unstable fractures, as defined with posterior ligamentous complex disruption, or patients with significant multisystem trauma will be considered for operative management. Operative fixation with decompression is used in patients with spinal cord compression as demonstrated by neurological dysfunction.

Complications from operative management include entrapment or injury to nerves, pain, or infection.

7. What are the options for bracing when nonoperative management is utilised?

Thoracic bracing may be used independently or in conjunction with cervical spine bracing. Orthosis for isolated thoracic spine fractures is termed *Thoracic Lumbar Sacral Orthosis* (TLSO) and commonly stabilise the T7-L5 region. Examples include the Cash TLSO brace, Jewett TLSO and Bi-valved TLSO. These braces aim to reduce movement with trunk flexion and encourage extension of the spine. The brace type will be determined by

the spinal team, by considering the fracture type, patient body habitus and past medical history.

Supporting resources

The following supporting documents are provided for this case discussion:

- 1. Anatomical spinal drawing
- 2. Xray thoracic spine and CT thoracic spine demonstrating level
- 3. Xray demonstrating crush fracture and MRI demonstrating cord injury
- 4. ASIA grading scale
- 5. RBWH Spine Orthosis Selection guide

Thoracic Bracing

1. Anatomical spinal drawing

Case courtesy of OpenStax College, Radiopaedia.org, rID: 42770

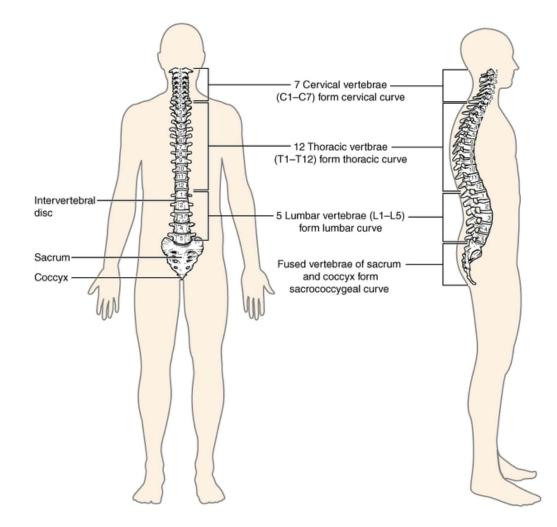

2. Xray thoracic spine

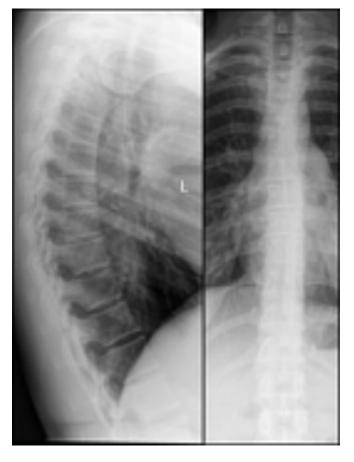

Reference: https://bit.ly/3SKtiCj

CT thoracic spine (level numbered)

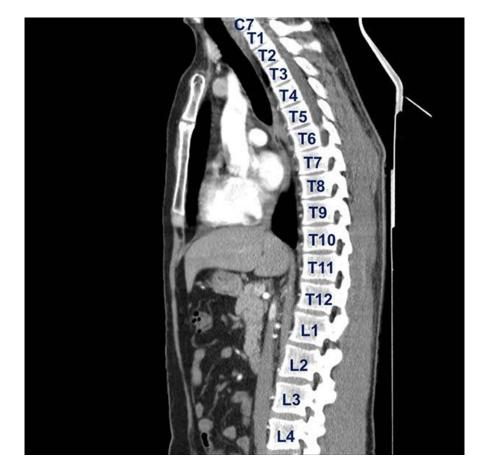

Reference: Rajasekaran S etal. Management of thoracolumbar spine trauma: An overview. *Indian J Orthop*. 2015;49(1):72-82. doi:10.4103/0019-5413.143914

3. Xray thoracic spine demonstrating crush fracture MRI of sam

MRI of same case with cord compression

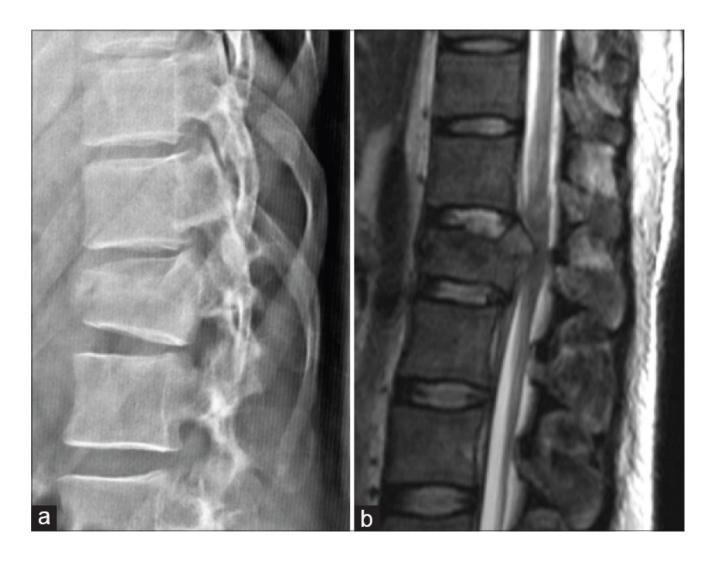

4. ASIA Scale

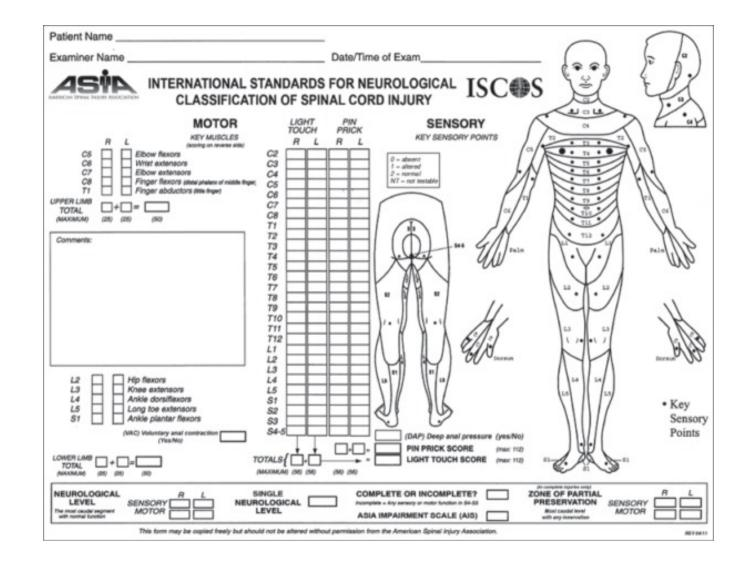

5. RBWH Spine Orthosis guide



Spine Orthosis Selection - SOS document

RBWH Feb2020

The purpose of this document is solely to provide guidelines on the management of different spinal injuries and offer an overview of different orthotic spinal bracing options. This document is <u>not</u> intended to be a prescription guideline. Patients admitted to the Royal Brisbane and Women's Hospital (RBWH) following a suspected or confirmed spinal injury are often placed on spinal precautions which can involve movement or positional restrictions depending on the injury. In many cases the patient may require a spinal orthosis to protect the spine from further injury or to maintain the spine in a neutral alignment. Establishing the level of the fracture, whether it is stable or unstable, and determining which movements need to be controlled; will aid the clinician in determining the most appropriate orthosis. All orthoses are prescribed by the medical team and should be fit by an orthotist or other allied heath/nursing professional who has received the appropriate training.

Hard Cervical Collars

Aspen Vista Collar	Miami J Select	Philadelphia Collar
		COL
 Stabilises C2-C5 Indications Limits flexion/extension, minimal rotation control Stable C fractures/ ligamentous injuries Adjustable chin height – one size fits most Extra short/stout neck – may need different collar Less pressure areas than a Philly Attaches to Aspen CTO 	 Stabilises C2-C5 Indications Limits flexion/extension, minimal rotation control Stable C fractures/ligamentous injuries Adjustable chin height – one size fits most Extra short/stout neck – may need different collar Less pressure areas than a Philly Attaches to Miami JTO Occian back available for pressure relief during prolonged bed rest. 	Stabilises C2-C5 Indications Limits flexion/extension, minimal rotation control Stable C fractures/ligamentous injuries Precautions <u>Not adjustable</u> – many different sizes <u>Risk of pressure areas -</u> Short term option Attaches to Philadelphia CTO \$
Precautions "Unstable fractures" \$\$ 	Precautions "Unstable fractures" \$\$ 	



Cervical Orthoses

Halo, Cervical Thoracic Orthoses (CTO) & Cervical Thoracic Lumbar Sacral Orthosis (CTLSO)

Ossur Halo Brace	Miami JTO	Minerva Brace	Bi-valved CTLSO
Stabilizes C4 C7		 Stabilizes C2-T2 	 Stabilizes C2 – L5
Stabilizes C1-C7 Indications	Stabilizes C2-T2 Indications	Indications	Indications
 <u>Most restrictive C-spine orthosis</u> Commonly upper cervical injuries (C1-C2) Aims to eliminate flexion, extension, rotation and lateral bending of C-spine Unstable C-spine fractures or injuries MRI compatible Precautions 	 Flexion/extension support Mild – moderate rotation support More comfortable and easier to don/doff than Minerva Precautions Posterior section not attached to collar – compromising some stability High level instability \$\$\$ 	 Flexion/extension support Mild – moderate rotation support Precautions High level instability Increased risk of pressure areas & more difficult to don/doff Frequent adjustments required. \$\$\$ 	 Very restrictive/supportive CTLSO in all 3 planes Maximum support to eliminate flexion/extension/lateral bending and reduce rotation Total contact design – decreased movement Custom moulded or prefabricated Precautions
 Pin site infection, pin loosening, pin migration 			 Difficult to fit to "non-average" sized patients Custom CTLSO – increased wait time
 Bone density (age >70, children) Cognitive issues or co-morbidities 			 Patient will require assistance donning/doffing
(geriatrics) • Falls risk			 Very hot \$\$\$\$\$
 <u>Halo reviews required every 2 weeks –</u> pin retention (regional patients) 			
 Patient compliance – review appointments, pin site cleaning 			
 Concomitant skull # with cervical involvement 			
 \$\$\$\$\$\$ 			

Jewitts TLSO

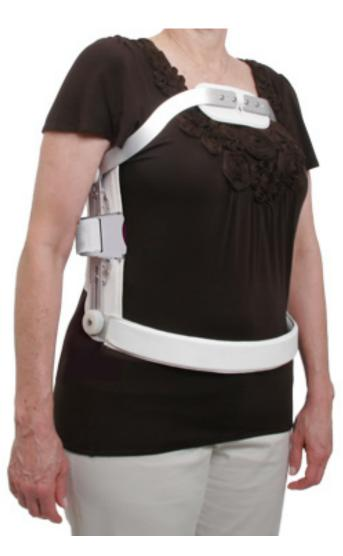

Acronyms and abbreviations

Term	Definition
TLSO	Thoracic lumbar sacral orthosis
СТ	Computed tomography
MRI	Magnetic resonance imaging

References

1. Rajasekaran, S., Kanna, R. M., & Shetty, A. P. (2015). *Management of thoracolumbar spine trauma: An overview*. Indian journal of orthopaedics, 49(1), 72–82. <u>https://bit.ly/3RBg1L0</u>

Share your feedback

Please complete our survey to help make Queensland Trauma Education better

The survey should take no more than 5 minutes to complete.

Scan the QR code or visit: https://www.surveymonkey.com/r/3FWL3ZD





Queensland Trauma Education Ward Trauma Care – Thoracic bracing: Case discussion – Facilitator resource kit

Published by the State of Queensland (Clinical Skills Development Service), 2022

Visit <u>csds.qld.edu.au/qte</u> Email <u>CSDS-Admin@health.qld.gov.au</u> Phone <u>+61 7 3646 6500</u>

